

Carotid plaque neovascularization detected with Superb Micro-vascular Imaging (SMI) ultrasound without using contrast media



Mahtab Zamani^{a,b}, MD; Karolina Skagen^{a,b}, MD, PhD, postdoc; David Russell^{a,b}, MD, Prof.; Mona Skjelland^{a,b}, MD, Prof.

a. Department of Neurology, Oslo University Hospital, Oslo, Norway

b. Institute of Clinical Medicine, University of Oslo, Oslo, Norway

Introduction

Ischemic stroke caused by thromboembolism from an unstable carotid artery plaque can be effectively prevented by carotid endarterectomy surgery (CEA)^{1,2}. In current clinical practice the selection of patients for CEA is based on the degree of carotid artery stenosis and presence or absence of cerebral ischemic symptoms. It has in recent years, however, become increasingly clear that the degree of carotid artery stenosis alone is not the best predictor of stroke risk. This has led to the concept of the “unstable plaque” for the description of carotid plaques that carry high risk of stroke irrespective of the degree of artery stenosis. Research has therefore increasingly focused on identifying factors other than degree of artery stenosis that are important for plaque destabilization. One of these factors is intraplaque neovascularization (IPN) which has been documented to play a key role in plaque instability³⁻⁷. With increasing degrees of vascularization, plaques become more prone to hemorrhage and rupture, making them unstable and increasing the risk of thromboembolic stroke.

Ultrasound visualization of the vasa vasorum (VV) and quantification of IPN has a potential important role in cerebrovascular risk assessment and may be a potential surrogate marker of carotid plaque instability and stroke risk.

Conventional Doppler based ultrasound, however, applies a filter to remove wall motion artifacts and clutter which also excludes the detection of low velocity blood flow signals from IPN^{8,9}. Both contrast-enhanced ultrasound (CEUS) and Superb Micro-vascular Imaging (SMI) have shown promise in

visualizing this neovascularization¹⁰⁻¹⁶. Indeed, several studies have found that IPN, assessed with CEUS, correlates well with micro-vessel density on histological assessments of excised plaques^{10,12,14}. CEUS requires, however, an intra-venous injection of a contrast agent with an associated risk which limits its use in clinical practice.

SMI is a new ultrasound imaging technique, developed to overcome the limitations of conventional Doppler ultrasound which enables the visualization of neo-vessels without the use of intravenous contrast. This technique applies an exclusive algorithm to differentiate true microvascular flow signals from wall motion artifacts and clutter, thereby allowing the visualization of intraplaque microvascular flow (IMVF) signals.

Recent studies comparing the detection of IPN using CEUS and comparing results with SMI demonstrated a good agreement between the two methods¹⁶⁻¹⁸. To secure validity of these results, IPN detection using SMI ultrasound should also be verified by histological assessments which were not carried out in most previous reports. We aimed therefore to assess the ability of SMI to detect carotid plaque IPN, compare the level of agreement between SMI and CEUS assessment of plaque IPN and correlate findings with histological analyses¹⁹.

Methods

Patients with internal carotid stenosis $\geq 50\%$ visiting our outpatient clinic from 2016 to 2018 were consecutively included in the study. Patients underwent conventional Doppler ultrasound, SMI and CEUS of the carotid arteries prior to carotid endarterectomy or at a routine ultrasonographic control for patients without cerebrovascular symptoms. Plaques from operated patients were assessed histologically.

Ultrasonography

Imaging was performed with Canon's Aplio ultrasound system using a 7.5 MHz linear probe on both carotid arteries for standard Doppler ultrasound, CEUS and SMI. The course of common carotid artery, carotid bifurcation and internal carotid arteries were examined in longitudinal and transverse planes in standard ultrasound. The degree of carotid artery stenosis was determined based on peak systolic and end diastolic velocities²⁰. Plaque echogenicity was classified visually in high-resolution B-mode grey-scale pictures as follows: 1. Uniformly hypoechoic, 2. Predominantly hypoechoic (hypoechoic with small hyperechoic regions), 3. Predominantly hyperechoic (hyperechoic with small $<25\%$ hypoechoic regions) or 4. Uniformly hyperechoic^{21,22}.

SMI and CEUS

For SMI assessments, plaques were firstly observed in transverse plane thereafter in longitudinal plane for two minutes and the video images were stored in the ultrasound scanner's hard drive. Static enhancements were excluded and moving enhancements were classified as IMVF.

CEUS was performed using a contrast-specific imaging mode with a low mechanical index (MI -0.12) to prevent destruction of contrast microbubbles (sized 1-11 μm). Patients received an intravenous bolus injection of 2.5 mL contrast microbubbles (Sono Vue; Bracco, Milan, Italy). Digital recordings were started when the contrast microbubbles arrived at the carotid artery bifurcation and continued for up to seven minutes. Native raw data was stored in the scanners hard drive for later off-line assessments. A time-intensity curve (TIC) was plotted using built-in quantification software. A ROI was manually drawn around the plaque and a second circular ROI was placed in the lumen of the artery as reference. Curve fitting was applied to the TIC and TIC derived peak intensity (PI) values were obtained. PI is the maximum intensity of the TIC compared to that for local blood flow in the ROI in the artery. This gives a quantitative measure of plaque enhancement.

IPN on both SMI and CEUS was assessed by two methods: A) IMVF was visually (semi-quantitatively) graded as follows: Grade 0: no IMVF within the plaque or IMVF confined to the adjacent adventitia, Grade 1: moving IMVF confined to the adventitial side, Grade 2: moving IMVF at the plaque shoulder, Grade 3: IMVF moving to the plaque core, Figure 1(B),

Figure 2 and Grade 4: extensive IMVF. B) quantitatively; for SMI a visual count of the IMVF signals was carried out and the number of neo-vessels observed in a two-minute SMI video clip was counted. For CEUS the TIC was plotted using built-in quantification software in order to obtain TIC derived PI values.

Histological assessments

Carotid plaques removed en bloc (intact) at endarterectomy were examined histologically and in each plaque section the number and diameter of vessels with a lumen diameter of 0.01 mm or greater were recorded. The plaques were also ranked based on the size of the measured areas of 1. Granulation tissue, 2. Lipid, 3. Inflammation and then given a total rank score by combining all three components. The IPN findings assessed using SMI and CEUS were compared and correlated to histological findings.

Results

Carotid plaque neovascularization detected using SMI

A total of 31 patients were included in the study. Ultrasound examinations of plaques using SMI visualized IMVF signals in 21 of the 31 plaques. A comparison of the 5-level visual classifications of IMVF using SMI and CEUS showed that patients with higher degrees of IMVF on SMI also had higher degrees of enhancement on CEUS (Grade 3) Figure 1. Patients with high neo-vessel counts on SMI also had higher grading of plaque enhancement on semi-quantitative CEUS and higher PI values on quantitative CEUS.

Carotid plaque enhancement and correlation with echogenicity on ultrasound

Hypoechoic plaques on B-mode ultrasound had significantly higher grades of IMVF signals, higher neo-vessel counts on SMI and enhancement on CEUS.

Intraplaque neovascularization SMI correlated with histology

Higher grades of IMVF on SMI were positively correlated to increasing number of observed neo-vessels on histological assessments. Increasing number of neo-vessels counted on SMI was also positively correlated to increased area of inflammation and the total plaque rank score assessed on histology.

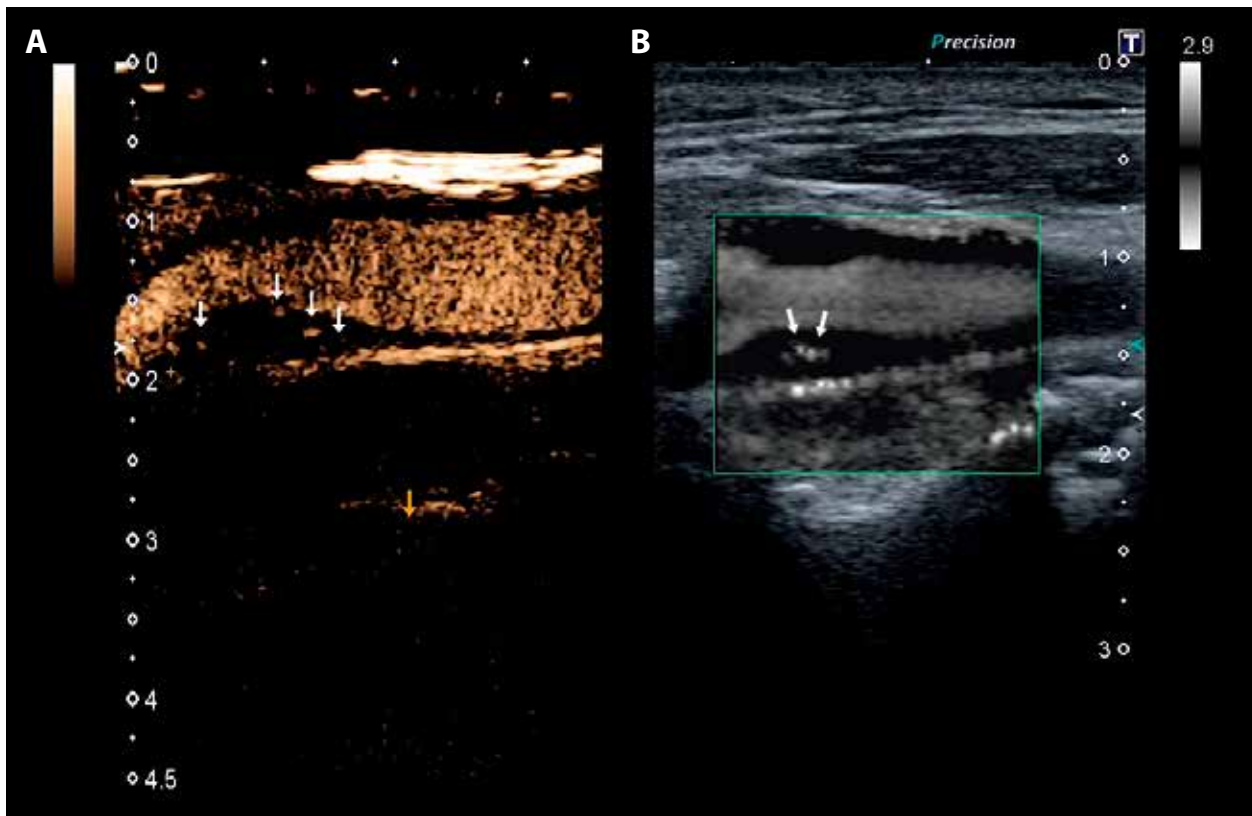

Figure 1 Contrast-enhanced ultrasound (CEUS) (A) and Superb Micro-vascular Imaging (SMI) (B). More than 70% carotid stenosis, predominantly hypoechoic plaque located at the far wall of the right internal carotid artery in an asymptomatic patient. (A, left) CEUS examination of the plaque. Contrast material influx is yellow in color, arrow points at contrast microbubble enhancement moving toward the plaque core and lumen, Grade 3. (B, right) SMI examination of the plaque. The SMI region of interest is positioned to show the entire plaque, arrow points at intraplaque microvascular flow (IMVF) signals moving towards the plaque core and lumen, Grade 3.

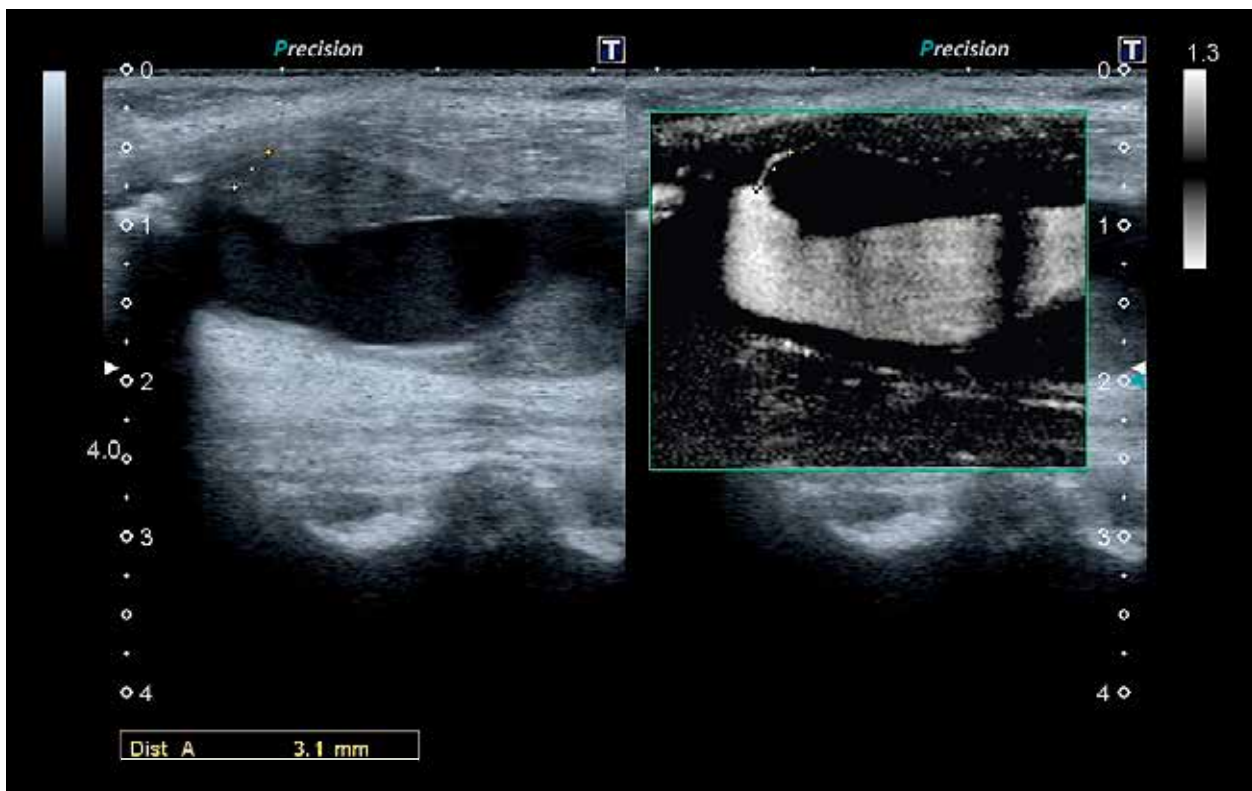

Figure 2 Conventional B-mode ultrasound with and without SMI in TwinView layout. More than 70% carotid stenosis, uniformly hypoechoic plaque located at right carotid artery bifurcation. Left, conventional B-mode ultrasound examination of the plaque. Right, duplicate of the B-mode as shown in the left picture subtracting the background information to focus only on vasculature with SMI and showing intraplaque neovascularization (IPN) in the plaque. Plus signs show the distance measurement of the IPN detected by SMI moving towards the plaque core, Grade 3.

Discussion

The main findings of this study were, firstly, with increasing degrees of IMVF on SMI ultrasound, the degree of enhancement on CEUS also increased. Secondly, increasing IMVF grades on SMI were significantly correlated to increasing number of neo-vessels on histology.

The finding in the current study of good correlation between SMI and CEUS is in keeping with three previous published reports which documented good consistency between SMI and CEUS in the evaluation of IPN¹⁶⁻¹⁸. However, histological analysis of neovascularization which is important to validate the finding of IPN was only included in one of these¹⁷.

In this current study, we applied the 5-level visual classification of IPN used by Chaolun Li¹², for the semi-quantitative CEUS assessments to our SMI analysis, as this represents in our view the simplest and most intuitive comparison between the two methods. For quantitative assessment of SMI the number of observed neo-vessels within the plaque was counted from a two-minute SMI video clip. This count was then compared with CEUS quantitative assessments (PI values) to which it was significantly, positively correlated. This current study is, to our knowledge, the first to carry out a comparison of both visual and quantitative findings with SMI and CEUS. This provides a more robust comparison of the two methods.

Previous studies on excised carotid plaques have reported a good correlation between micro-vessel density on histology and degree of enhancement on CEUS^{10,23}. The majority of these studies used immunological markers of vascularization such as CD31 staining^{10,14}. In this current study, micro-vessels were defined histologically by direct observations of the vessel endothelial cells allowing for the number of micro-vessels in each plaque to be counted. With this assessment, we found that plaques with higher IMVF SMI counts had higher numbers of neo-vessels and also larger areas of inflammation. This is in agreement with previous studies^{14,17}, where areas of inflammation on histology were defined as the direct observation of macrophages. Higher percentages of macrophage infiltration were found in plaques from

patients with higher grades of IPN on CEUS¹⁴. Inflammation plays a key role in atherosclerosis with macrophages and T-lymphocytes recruited during all stages of the disease leading to formation of a necrotic core and a destabilization of the plaque. In addition inflammation is also triggering fibrosis which stabilizes the plaque²⁴. This fibrosis starts with formation of granulation tissue which is rich in micro-vessels that are prone to leakage and rupture. We observed this phenomenon on histological assessments as accumulation of red blood cells around micro-vessels in granulation tissue and a lack of surrounding erythrocytes around micro-vessels in fibrotic tissue area. We interpreted the observation of extravasated erythrocytes around micro-vessels in granulation tissue as intraplaque hemorrhage (IPH) secondary to the vessel disruption owing to loss of endothelial integrity. The absence of such erythrocytes around micro-vessels found in fibrotic tissue was interpreted as representative of more maturely developed and stable vessels. In the current study, plaques were therefore histologically assessed using a total plaque rank score which was based on these three tissue components (inflammation, granulation tissue and lipids) known to play a key role in IPN formation. We found that plaques with high total rank scores had higher neo-vessel counts on SMI and higher peak intensity enhancements on quantitative CEUS. This is in keeping with increasing scientific evidence supporting a key role for inflammation in plaque destabilization and thromboembolic stroke risk.

Low echogenicity on B-mode ultrasound is documented to be correlated with both histopathological features of plaque instability¹⁰ as well as an increased risk of stroke. A recent study done by Zhang et al¹⁷ reported an increase in CEUS enhancement levels in low echogenic plaques. We found that hypoechoic plaques on B-mode ultrasound had both higher degrees of IMVF on SMI and higher degrees of enhancement on CEUS.

Conclusion

Our results provide promising evidence that SMI may be a useful tool in bed-side assessment of IPN with a significant advantage over CEUS of not requiring an intravenous contrast injection, allowing for easier use in routine clinical practice.

References:

1. Gasecki AP, Eliasziw M, Ferguson GG, Hachinski V, Barnett HJ, Group NASCET. Long-term prognosis and effect of endarterectomy in patients with symptomatic severe carotid stenosis and contralateral carotid stenosis or occlusion: Results from nascet. *Journal of neurosurgery*. 1995;83:778-782
2. Group ECSTC. Randomised trial of endarterectomy for recently symptomatic carotid stenosis: Final results of the mrc european carotid surgery trial (ecst). *The Lancet*. 1998;351:1379-1387
3. Chang X, Feng J, Ruan L, Shang J, Yang Y, Sun J, et al. Positive correlation between neovascularization degree of carotid atherosclerosis determined by contrast-enhanced ultrasound and level of serum c-reactive protein. *VASA. Zeitschrift fur Gefasskrankheiten*. 2015;44:187-194
4. Xu J, Lu X, Shi GP. Vasa vasorum in atherosclerosis and clinical significance. *International journal of molecular sciences*. 2015;16:11574-11608
5. Akkus Z, van Burken G, van den Oord SC, Schinkel AF, de Jong N, van der Steen AF, et al. Carotid intraplaque neovascularization quantification software (cinqs). *IEEE journal of biomedical and health informatics*. 2015;19:332-338
6. Moreno PR, Purushothaman KR, Fuster V, Echeverri D, Truszczynska H, Sharma SK, et al. Plaque neovascularization is increased in ruptured atherosclerotic lesions of human aorta: Implications for plaque vulnerability. *Circulation*. 2004;110:2032-2038
7. McCarthy MJ, Loftus IM, Thompson MM, Jones L, London NJ, Bell PR, et al. Angiogenesis and the atherosclerotic carotid plaque: An association between symptomatology and plaque morphology. *Journal of vascular surgery*. 1999;30:261-268
8. Fleiner M, Kummer M, Mirlacher M, Sauter G, Cathomas G, Krapf R, et al. Arterial neovascularization and inflammation in vulnerable patients: Early and late signs of symptomatic atherosclerosis. *Circulation*. 2004;110:2843-2850
9. Wilson SR, Greenbaum LD, Goldberg BB. Contrast-enhanced ultrasound: What is the evidence and what are the obstacles? *American Journal of Roentgenology*. 2009;193:55-60
10. Coli S, Magnoni M, Sangiorgi G, Marrocco-Trischitta MM, Melisurgo G, Mauriello A, et al. Contrast-enhanced ultrasound imaging of intraplaque neovascularization in carotid arteries: Correlation with histology and plaque echogenicity. *Journal of the American College of Cardiology*. 2008;52:223-230
11. Huang Pt, Huang Fg, Zou Cp, Sun Hy, Tian Xq, Yang Y, et al. Contrast-enhanced sonographic characteristics of neovascularization in carotid atherosclerotic plaques. *Journal of Clinical Ultrasound*. 2008;36:346-351
12. Li C, He W, Guo D, Chen L, Jin X, Wang W, et al. Quantification of carotid plaque neovascularization using contrast-enhanced ultrasound with histopathologic validation. *Ultrasound in medicine & biology*. 2014;40:1827-1833
13. Rafailidis V, Pitoulis G, Kouskouras K, Rafailidis D. Contrast-enhanced ultrasonography of the carotids. *Ultrasonography (Seoul, Korea)*. 2015
14. Schmidt C, Fischer T, Rückert R-I, Oberwahrenbrock T, Harms L, Kronenberg G, et al. Identification of neovascularization by contrast-enhanced ultrasound to detect unstable carotid stenosis. *PloS one*. 2017;12:e0175331
15. Hoshino M, Shimizu T, Ogura H, Hagiwara Y, Takao N, Soga K, et al. Intraplaque microvascular flow signal in superb microvascular imaging and magnetic resonance imaging carotid plaque imaging in patients with atheromatous carotid artery stenosis. *Journal of Stroke and Cerebrovascular Diseases*. 2018;27:3529-3534
16. Oura K, Kato T, Ohba H, Terayama Y. Evaluation of intraplaque neovascularization using superb microvascular imaging and contrast-enhanced ultrasonography. *Journal of Stroke and Cerebrovascular Diseases*. 2018
17. Zhang H, Du J, Wang H, Wang H, Jiang J, Zhao J, et al. Comparison of diagnostic values of ultrasound micro-flow imaging and contrast-enhanced ultrasound for neovascularization in carotid plaques. *Experimental and therapeutic medicine*. 2017;14:680-688
18. Zhu Y-C, Jiang X-Z, Bai Q-K, Deng S-H, Zhang Y, Zhang Z-P, et al. Evaluating the efficacy of atorvastatin on patients with carotid plaque by an innovative ultrasonography. *Journal of Stroke and Cerebrovascular Diseases*. 2018
19. Zamani M, Skagen K, Scott H, Lindberg B, Russell D, Skjelland M. Carotid Plaque Neovascularization Detected With Superb Microvascular Imaging Ultrasound Without Using Contrast Media. *Stroke*. 2019;50(11):3121-3127
20. Grant EG, Benson CB, Moneta GL, Alexandrov AV, Baker JD, Bluth EI, et al. Carotid artery stenosis: Grayscale and doppler ultrasound diagnosis--society of radiologists in ultrasound consensus conference. *Ultrasound quarterly*. 2003;19:190-198
21. Arnold J, Modaresi K, Thomas N, Taylor P, Padayachee T. Carotid plaque characterization by duplex scanning: Observer error may undermine current clinical trials. *Stroke*. 1999;30:61-65
22. Gray-Weale A, Graham J, Burnett J, Byrne K, Lusby R. Carotid artery atheroma: Comparison of preoperative b-mode ultrasound appearance with carotid endarterectomy specimen pathology. *The Journal of cardiovascular surgery*. 1988;29:676-681
23. Giannoni M, Vicenzini E, Citone M, Ricciardi M, Irace L, Laurito A, et al. Contrast carotid ultrasound for the detection of unstable plaques with neoangiogenesis: A pilot study. *European Journal of Vascular and Endovascular Surgery*. 2009;37:722-727
24. Nakahara T, Dweck MR, Narula N, Pisapia D, Narula J, Strauss HW. Coronary artery calcification: From mechanism to molecular imaging. *Cardiovascular Imaging*. 2017;10(5):582-593.

CANON MEDICAL SYSTEMS CORPORATION

<https://global.medical.canon>

©Canon Medical Systems Corporation 2022. All rights reserved.
Design and specifications are subject to change without notice.
MWPUS0010EA 2022-05 CMSC/Produced in Japan

Canon Medical Systems Corporation meets internationally recognized standards for Quality Management System ISO 9001, ISO 13485. Canon Medical Systems Corporation meets the Environmental Management System standard ISO 14001.

Aplio, TwinView and Made for Life are trademarks of Canon Medical Systems Corporation.

The clinical results described in this paper are the experience of the author.
Results may vary due to clinical setting, patient presentation and other factors.

Made For life